

https://twinkle.repo.nii.ac.jp

Diffuse Intracystic Papillary Neoplasm Indistinguishable from Gallbladder Cancer: A Case Report

メタデータ	言語: eng
	出版者:
	公開日: 2019-03-15
	キーワード (Ja):
	キーワード (En):
	作成者: SHIOZAWA, Shunichi, KUHARA, Kotaro, USUI,
	Takebumi, TSUCHIYA, Akira, MIYAUCHI, Tatsuomi,
	KONO, Teppei, SHIMOJIMA, Yukio, HAYASHI, Momoko,
	YAMAGUCHI, Kentaro, YOKOMIZO, Hajime,
	SHIMAKAWA, Takeshi, YOSHIMATSU, Kazuhiko,
	KATSUBE, Takao, NARITAKA, Yoshihiko
	メールアドレス:
	所属:
URL	http://hdl.handle.net/10470/00032124

Case Report

Diffuse Intracystic Papillary Neoplasm Indistinguishable from Gallbladder Cancer: A Case Report

Shunichi SHIOZAWA, Kotaro KUHARA, Takebumi USUI, Akira TSUCHIYA, Tatsuomi MIYAUCHI, Teppei KONO, Yukio SHIMOJIMA, Momoko HAYASHI, Kentaro YAMAGUCHI, Hajime YOKOMIZO, Takeshi SHIMAKAWA, Kazuhiko YOSHIMATSU, Takao KATSUBE, and Yoshihiko NARITAKA

Department of Surgery, Tokyo Women's Medical University Medical Center East, Tokyo, Japan (Accepted August 22, 2018) (Advance Publication by J-STAGE October 25, 2018)

This report describes a patient who underwent resection for an intracystic papillary neoplasm (ICPN) classified by the World Health Organization in 2010 as a pre-cancerous or early cancerous tumor of the gallbladder. The patient was a 70-year-old Japanese woman who was hospitalized for hepatic dysfunction and jaundice. Various imaging tests revealed multiple papillary tumors, present mainly in the gallbladder lumen as well as infiltrating the intra- and extra-hepatic bile ducts and the liver. Advanced gallbladder cancer was suspected. The patient underwent extended right hepatectomy and resection of the extrahepatic bile duct and regional lymph nodes along with hepatico-jejunostomy. However, the gallbladder tumor was diagnosed immuno-histopathologically as intestinal-type ICPN with high-grade dysplasia. ICPN has been described as a gallbladder papilloma (papillomatosis), comparable to benign gallbladder lesions. To date, however, there have been no reports of patients with multiple tumors in the gallbladder lumen resulting in an ICPN of large diameter. As ICPN is regarded as a pre-cancerous or early cancerous tumor of the gallbladder, the method of diagnosis and histopathological classification require standardization.

Key Words: intracystic papillary neoplasm (ICPN), intraductal papillary neoplasm of bile duct (IPNB), gallbladder papillomatosis, gallbladder cancer

Introduction

To date, most papilliform tumors growing in the intraand extra-hepatic bile duct epithelium have been recognized as benign lesions¹⁾²⁾, although some tumors are regarded as borderline-low grade malignancies³⁾. Intracystic papillary neoplasms (ICPN) are papilliform growths of tumorous lesions in the gallbladder. These tumors include intrabiliary lesions, called intraductal papillary neoplasms of the bile duct (IPNB), classified by the World Health Organization in 2010 WHO as pre-cancerous/ early cancerous lesions of the gallbladder^{4/5)}. The pathologic morphology and clinical characteristics of IPNB are similar to those of intraductal papillary mucinous neoplasms (IPMN)⁶⁾, which are regarded as a pancreatic disease. To date, however, little is known about the car-

Corresponding Author: Shunichi Shiozawa, Department of Surgery, Tokyo Women's Medical University Medical Center East, 2-1-10 Nishiogu, Arakawa-ku, Tokyo 116-8567, Japan

E-mail: tansiosu@twmu.ac.jp

doi: 10.24488/twmuj.2018006

Copyright © 2018 Society of Tokyo Women's Medical University

cinogenetic mechanisms and progression of ICPN.

We recently encountered a patient who underwent resection of diffuse ICPN in the gallbladder, accompanied by intra- and extra-hepatic bile duct infiltration. The lesion was found to be a papillomatous tumor indistinguishable from advanced gallbladder cancer. This report describes our findings in this patient.

Case Report

A 70-year-old Japanese woman was urgently admitted to our department in December 2012 for upper abdominal

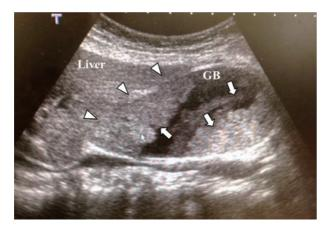

Fig. 1 Abdominal ultrasonography

Abdominal ultrasonography, showing multiple papilliform tumors at mixed echo level in the gallbladder lumen (arrows). The border between the gallbladder and liver was unclear, which was evidence of liver infiltration by the tumors (arrowheads). GB, gallbladder. pain after eating. Her prior history included emphysema due to long-term smoking. Her family history was unremarkable. Blood tests showed a white blood cell (WBC) count of 18,700 /µl, and a serum C-reactive protein (CRP) concentration of 8.63 mg/dl, indicating a serious inflammatory reaction. Her serum aspartate aminotransferase (AST), alanine aminotransferase (ALT), alkaline phosphatase (ALP), and total bilirubin concentrations were 1,100 IU/l, 627 IU/l, 1,426 IU/l, and 6.3 mg/dl, respectively, indicating hepatic dysfunction, and jaundice was observed. Her carcinoembryonic antigen (CEA) and cancer antigen 19-9 (CA 19-9) concentrations were 16.2 ng/ml and 369 U/ml, respectively, both of which were high. We determined that the inflammation was caused by mild acute cholangitis, but this gradually resolved with conservative treatment. Abdominal ultrasound (US) revealed swelling of the gallbladder, to 114×45 mm, and a papillomatous tumor with widespread growth in the lumen. In addition, the border between the gallbladder and liver was unclear, which is evidence of suspected liver invasion by the tumor (Fig. 1). Multi detector-row contrast-enhanced computed tomography (CT) revealed many multiple papilliform tumors in the swollen gallbladder. Coronal cross-sectional CT showed marked retraction of the right branch and right hepatic duct of the portal vein, along with enlargement of the secondary branches of the intrahepatic bile ducts at the periphery (Fig. 2). Magnetic resonance imaging (MRI) revealed that the tumor in the gallbladder lumen was of low inten-

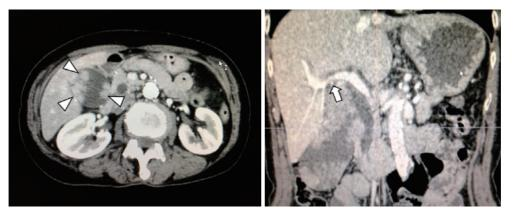

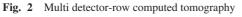

Multi detector-row computed tomography (CT), showing the growth of multiple tumors in the lumen due to the contrast effect in the gallbladder (arrowheads). The coronal cross-sectional CT shows that the right primary branch of the portal vein was stenosed, a finding suggesting direct tumor infiltration (arrow).

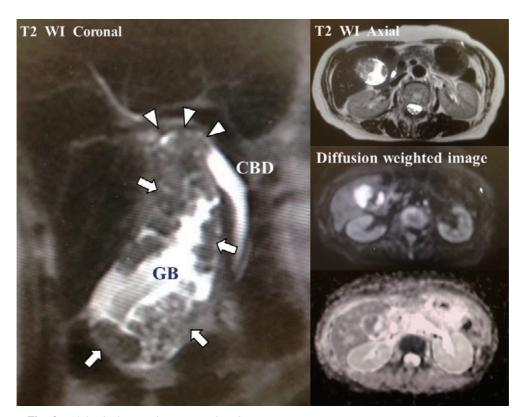

Fig. 3 Abdominal magnetic resonance imaging T2 weighted image (WI) showing shrinkage of the common hepatic duct and right hepatic duct (arrowheads) due to retraction by the multiple tumors (arrows) in the gallbladder lumen. Diffusion weighted imaging (DWI) of the gallbladder tumors yielded high signals, and the apparent diffusion coefficient (ADC) was low.

CBD, common bile duct; GB, gallbladder.

sity in T1 and high intensity in T2 and diffusion weighted images. On the latter, however, the apparent diffusion coefficient (ADC) map was decreased, resulting in the diagnosis of a tumor with malignant potential (Fig. 3). Endoscopic retrograde cholangiography (ERC) showed enlargement of the extrahepatic bile duct diameter to 12 mm, as well as stenosis due to retraction in the downwards direction from the right hepatic bile duct through the common hepatic bile duct. Because the cystic duct was interrupted behind the common bile duct, imaging of the gallbladder was not feasible. Cytologic assessment showed that the bile sampled from the bile duct interior was class IIb, with no malignant cells detected. Finally, we strongly suspected that the tumor was gallbladder cancer of papillary infiltrating type from these findings. And the liver function just before operation was within liver damage A.

After obtaining written informed consent from the patient, surgery was performed in January 2015. Operative findings included a markedly swollen gallbladder with whitened serosa. Perioperative US revealed that the border between the gallbladder and liver was unclear. The right side of the hepatic portal area was strongly adherent to the neck region of the gallbladder making it impossible to visualize the gallbladder. These operative findings suggested gallbladder cancer and direct invasion of the right hepatic lobe. Therefore, extended right hepatectomy and resection of the extrahepatic bile duct and regional lymph nodes with hepatico-jejunostomy were performed. The operative time was 382 min and the volume of blood lost was 1,015 ml.

Macroscopic examination of the resected specimen revealed irregular thickening of the gallbladder wall and the aggregation of multiple pedunculatedsemipedunculated papillomatous tumors in the lumen. These tumors were confined to the gallbladder neck and strongly adhered to the right hepatic bile duct (**Fig. 4**). However, microscopic examination showed that the tumor cells had cuboid or cylindrical nuclei, with no evidence of nucleolar enlargement. The part thought to be direct invasion from the gallbladder cancer was strong

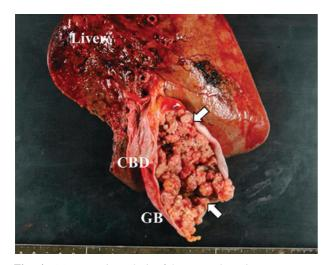

Fig. 4 Macroscopic analysis of the resected specimen. Macroscopic analysis of the resected specimen, showing that the gallbladder lumen was packed with swollen papilliform growth (arrows). The gallbladder cervix showed extensive adherence from the common hepatic duct to the right porta hepatis, forming a tumor mass.

CBD, common bile duct; GB, gallbladder.

benign inflammatory findings. Moreover, the Ki-67 proliferation-index (MIB-1) of one area was higher than those of the other areas; although mixed with areas of high neoplastic ducts, there was no evidence of vascular, lymph duct or lymph node metastasis. On immunostaining, the cells were focally positive for mucin core protein (MUC) 1, diffusely positive for cytokeratin (CK) 20, and negative for MUC2, MUC6, and CK7. Based on these findings, the tumor was diagnosed as intestinal-type ICPN with high-grade dysplasia (Fig. 5). Her postoperative course was uneventful, with no complications, and the patient was discharged on day 22. To date, 5 years and 4 months after surgery, the patient has shown no recurrence of symptoms. Her high preoperative CEA and CA19-9 concentrations decreased rapidly after surgery and have since remained in their normal ranges.

Discussion

Most gallbladder cancers are diagnosed at an advanced stage, with few patients being candidates for surgical resection. Therefore, diagnosis at an early or preneoplastic stage can enhance treatment outcomes. Lesions with pa-

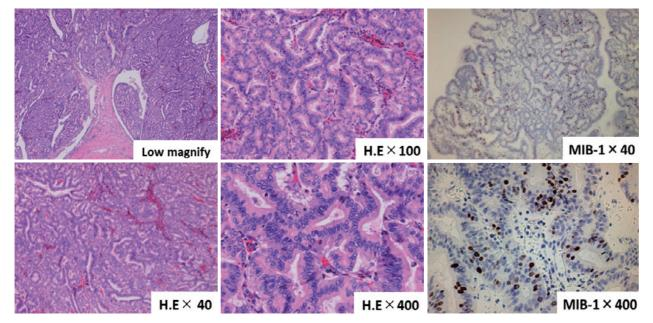

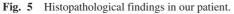

Histoimmunopathologic findings, showing that most cells retained polarity and the nuclei and chromatin showed no clear evidence of malignancy on hematoxylin-eosin (HE) staining (\times 40, \times 100, \times 400). The tumor consisted mainly of non-invasive, highly deformed papillotubular mucosal epithelium. Ki-67 proliferation-index (MIB-1) staining showed that the density of the neoplastic duct was low (\times 40, \times 400). The tumor was diagnosed as an intracystic papillary neoplasm with high-grade intraepithelial neoplasia.

49

pilliform growth have been described as papillary adenomas (adenomatosis) and papillomas (papillomatosis) of the gallbladder based on the degree of cellular atypia and morphological characteristics⁷. There is no international consensus on their histopathological category and its identification has therefore been chaotic. All tumors with papilliform development in the biliary lumen were found to be either highly differentiated papilliform adenocarcinomas or borderline lesions with a morphology and clinical condition similar to those of IPMN^{8/9)}. This led to proposals that bile duct lesions be defined as IPNBs and gallbladder lesions as ICPN. The 2010 World Health Organization classification of tumors of the digestive system categorized ICPN as early or preneoplastic forms of biliary cancer⁴⁾⁵⁾. Therefore, the tumor in our patient corresponded to a gallbladder papillomatosis in western patients⁷⁾ or to an ICPN. Gallbladder papillomatoses reported to date are comparatively rare benign tumors¹⁰⁾¹¹⁾, although an ICPN was recently reported to be a borderline low-grade malignant lesion. Gallbladder lesions may develop into cancers via ICPN. The clinicopathological characteristics of ICPN include (a) an intramucosal location, (b) non-infiltrative properties, (c) a papilliform morphology, (d) size ≥ 10 mm, (e) a compact appearance, and (f) a clear surrounding mucosa and border. As in our patient, ICPN with abnormal findings in the intra- and extra-hepatic bile ducts occupying most of the gallbladder lumen are very rare¹²⁾. ICPN usually arise from intrabiliary lesions and, in the absence of cholecystitis, patients appear asymptomatic during early stages, with cholestasis and jaundice usually not observed even on blood biochemistry tests. Tumor enlargement, as in our patient, can induce inflammation in the surrounding organs, with serum CEA and CA19-9 concentrations increasing due to cholestasis. The tumor may not always contribute to a diagnosis of malignant potential. Moreover, although imaging frequently shows characteristic papillomatous elevated lesions, as in our patient, most of the tumors are present in the gallbladder lumen. The occurrence of abnormal findings in the surrounding organs makes it very difficult to differentiate ICPN and gallbladder cancer. Positron emission tomography (PET)-CT and endoscopic US-fine needle aspiration (EUS-FNA)¹³⁾ will likely contribute in future to the preoperative diagnosis of ICPN.

The recommended treatment in patients with suspected

ICPN is surgical resection, based on the malignant neoplasm of the gallbladder and the high potential for malignant transformation. Our patient underwent surgery due to the suspicion of advanced gallbladder cancer with invasion of the intra- and extra-hepatic bile ducts and liver infiltration. However, the extent of resection of large, multiform tumors is based on preoperative imaging¹⁴⁾. In the future, for a similar case, there is scope for investigating how to avoid excessive invasive surgery, and considering the malignant potential of ICPN, perfect surgical resection aimed at total biopsy of the lesioned area is required. Curative surgical resection of ICPN in the absence of invasion has been associated with a 3-year overall survival rate of 90%, which is comparatively $good^{12}$.

Two carcinogenic pathways have been identified in gallbladder cancer, the adenoma-carcinoma sequence and de novo carcinogenesis¹⁵⁾. The characteristics of gallbladder lesions, however, are similar to those of tumors derived from the epithelium of other organs¹⁶⁾. However, characteristics that can lead to early diagnosis have not been determined. Assessment of additional patients with this condition will likely contribute to improvements in prognosis.

Conclusion

This report describes a patient with an ICPN indistinguishable from a gallbladder cancer. Histopathologically, ICPN are early or preneoplastic lesions of the gallbladder, suggesting a need for surgical treatment. Accumulation of data on patients diagnosed early and those with ICPN may improve treatment outcomes in patients with gallbladder cancer.

Acknowledgements

The authors thank Professor Mariko Fujibayashi for providing pathological and technical assistance in the immunohistochemical studies.

Conflicts of Interest: The authors declare that there is no conflict of interest regarding the publication of this article.

References

¹⁾ Yeung YP, AhChong K, Chung CK et al: Biliary papil-

lomatosis: report of seven cases and review of English literature. J Hepatobiliary Pancreat Surg 10 (5): 390– 395, 2003

- Lee SS, Kim MH, Lee SK et al: Clinicopathologic review of 58 patients with biliary papillomatosis. Cancer 100 (4): 783–793, 2004
- Sato H, Sato Y, Harada K et al: Metachronous intracystic and intraductal papillary neoplasms of the biliary tree. World J Gastroenterol 19: 6125–6126, 2013
- Nakanuma Y, Curado YP, Franceschi S et al: Intrahepatic cholangiocarcinoma. *In* WHO Classification of Tumours of the Digestive System, Fourth Edition (Bosman FT, Carneiro F, Hruban RH et al eds), pp217–224, IARC Press, Lyon (2010)
- 5) Albores-Saavedra J, Kloppel G, Adsay NV et al: Carcinoma of the gallbladder and extrahepatic bile ducts. *In* WHO Classification of Tumours of the Digestive System, Fourth Edition (Bosman FT, Carneiro F, Hruban RH et al eds), pp266–273, IARC Press, Lyon (2010)
- 6) Adsay NV, Conlon KC, Zee SY et al: Intraductal papillary-mucinous neoplasms of the pancreas: an analysis of in situ and invasive carcinomas in 28 patients. Cancer 94 (1): 62–77, 2002
- Vibert E, Dokmak S, Belghiti J: Surgical strategy of biliary papillomatosis in Western countries. J Hepatobiliary Pancreat Sci 17 (3): 241–245, 2010
- Chen TC, Nakanuma Y, Zen Y et al: Intraductal papillary neoplasia of the liver associated with hepatolithiasis. Hepatology 34 (4): 651–658, 2001
- 9) Zen Y, Sasaki M, Fujii T et al: Different expression patterns of mucin core proteins and cytokeratins during intrahepatic cholangiocarcinogenesis from biliary intraepithelial neoplasia and intraductal papillary neoplasm of the bile duct--an immunohistochemical study of 110 cases of hepatolithiasis. J Hepatol 44 (2): 350–358, 2006

- Kane CF, Brown CH, Hoerr SO: Papilloma of the gallbladder; report of eight cases. Am J Surg 83 (2): 161– 164, 1952
- 11) Nakanuma Y, Sripa B, Vantanasapt V et al: Intrahepatic cholangiocarcinoma. *In* World Health Organization Classification of Tumours. Pathology and Genetics of Tumours of the Digestive System (Hamilton SR, Aaltonen LA eds), pp173–180, IARC Press, Lyon (2000)
- 12) Adsay V, Jang KT, Roa JC et al: Intracholecystic papillary-tubular neoplasms (ICPN) of the gallbladder (neoplastic polyps, adenomas, and papillary neoplasms that are ≥1.0 cm): clinicopathologic and immunnohistochemical analysis of 123 cases. Am J Surg Pathol 36 (9): 1279–1301, 2012
- 13) Hijioka S, Hara K, Mizuno N et al: Diagnostic yield of endoscopic retrograde cholangiography and of EUSguided fine needle aspiration sampling in gallbladder carcinomas. J Hepatobiliary Pancreat Sci 19 (6): 650– 655, 2012
- 14) Kim JK, Hwang HK, Park JS et al: Left hemihepatectomy and caudate lobectomy and complete extrahepatic bile duct resection using transduodenal approach for hilar cholangiocarcinoma arising from biliary papillomatosis. J Surg Oncol 98 (2): 139–142, 2008
- 15) Aishima S, Iguchi T, Fujita N et al: Histological and immunohistological findings in biliary intraepithelial neoplasia arising from a background of chronic biliary disease compared with liver cirrhosis of non-biliary aetiology. Histopathology 59 (5): 867–875, 2011
- 16) Albores-Saavedra J, Chablé-Montero F, González-Romo MA et al: Adenomas of gallbladder. Morphologic features, expression of gastric and intestinal mucins, and incidence of high-grade dysplasia/carcinoma in situ and invasive carcinoma. Hum Pathol 43 (9): 1506–1513, 2012